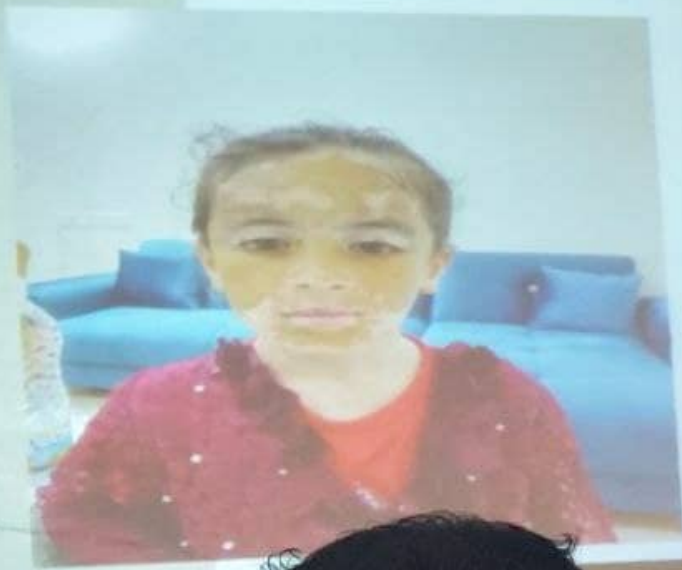




hyperpigmentio

n

vitiligo

1 Type
2 Treat





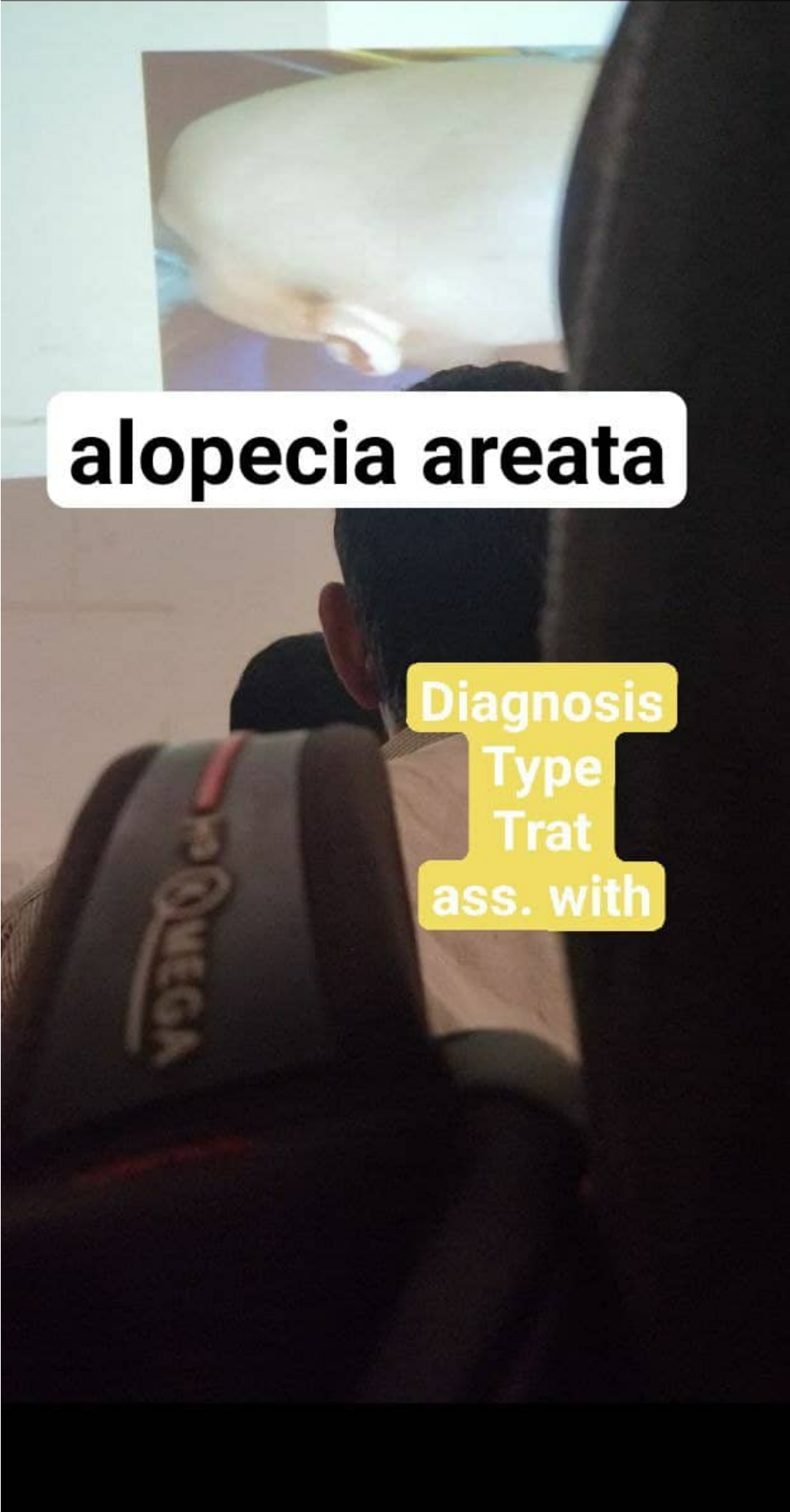

alopecia areata

Diagnosis
Type
Trat
ass. with



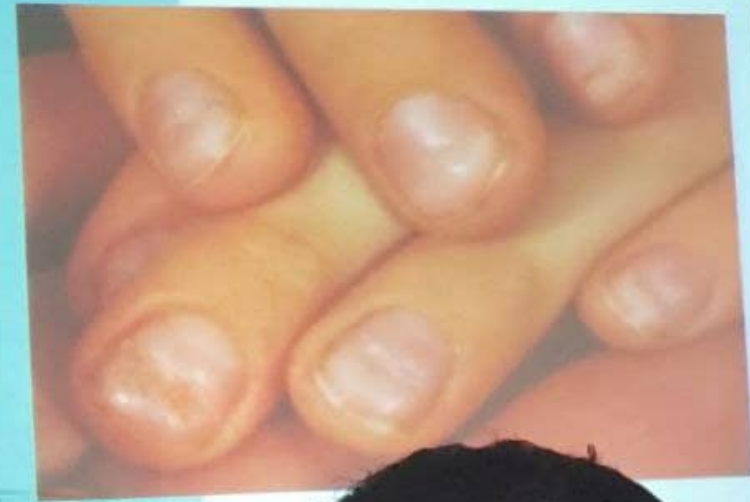

**pues line
=telogen
effluvium**

causes



**lichen planus of
face**

**treat
ass with**



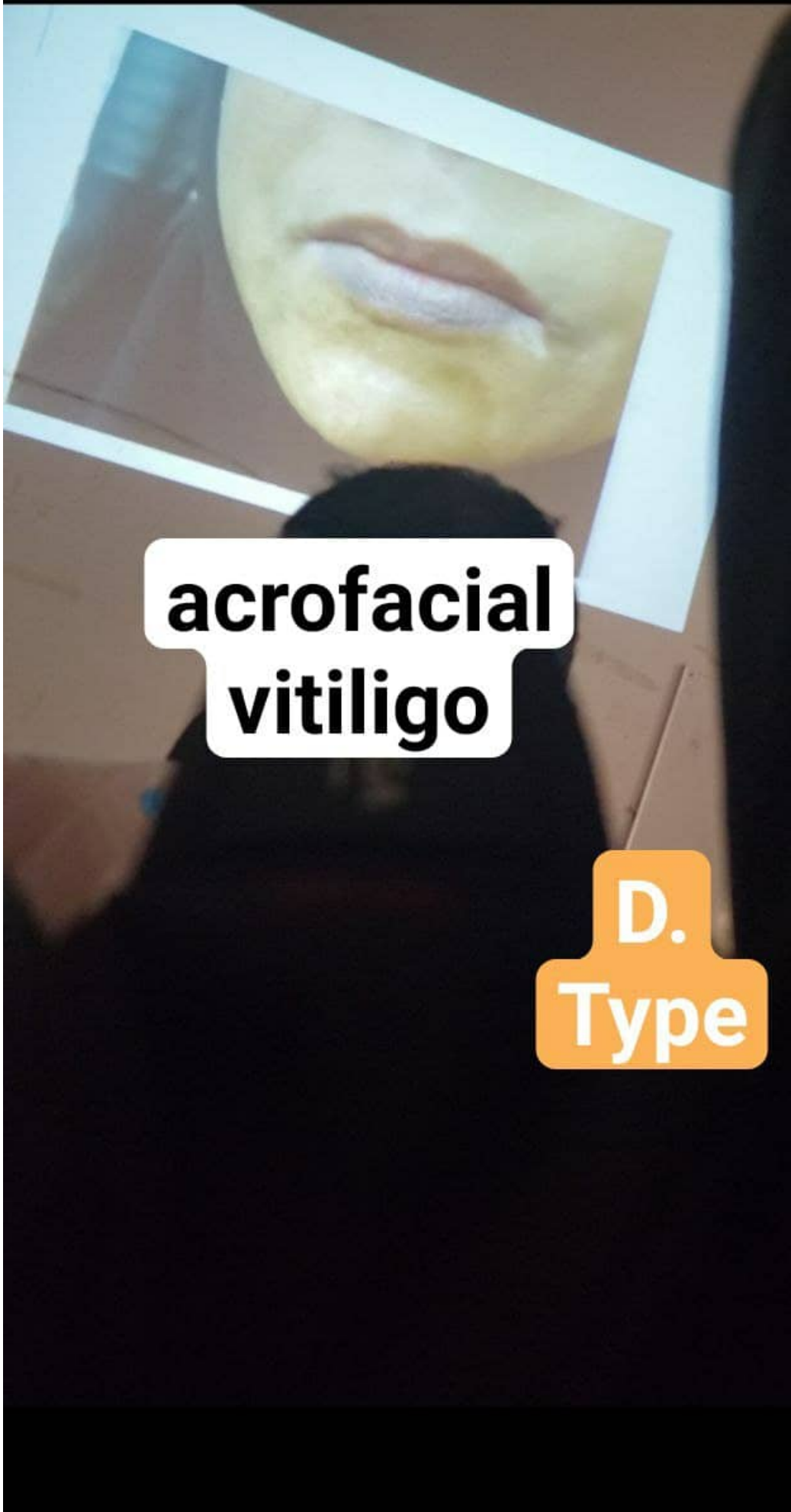

**acrofacial
vitiligo**

**D.
Type**



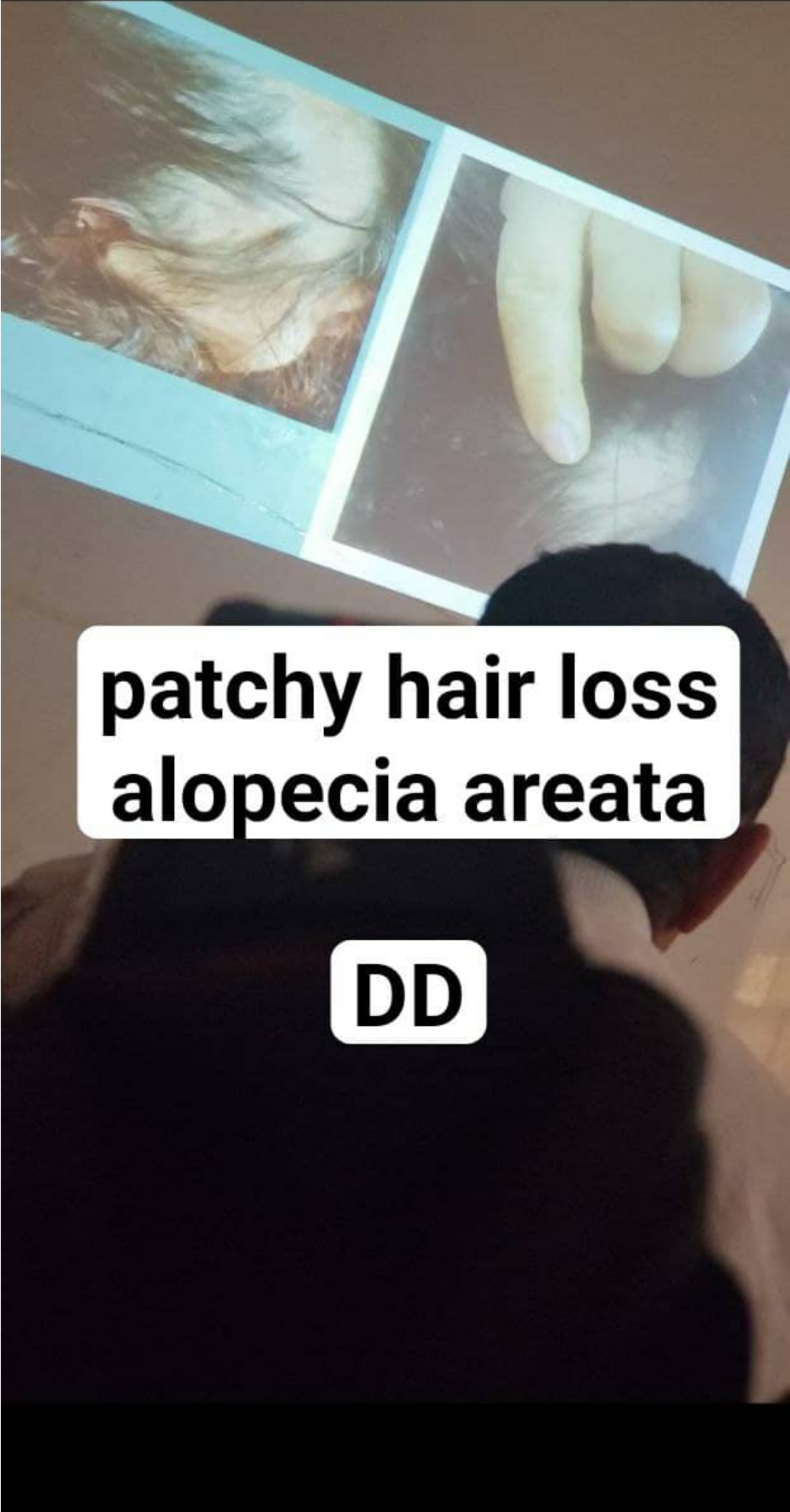

**patchy hair loss
alopecia areata**

DD



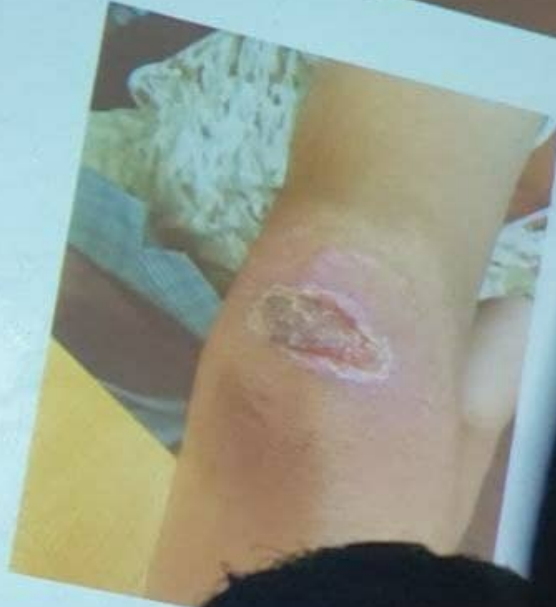

ecthyma

DD

بتجيب هيستوري

وتعرف اذا

acute or chronic

leishmana >
1 diagnostic test
2 treat



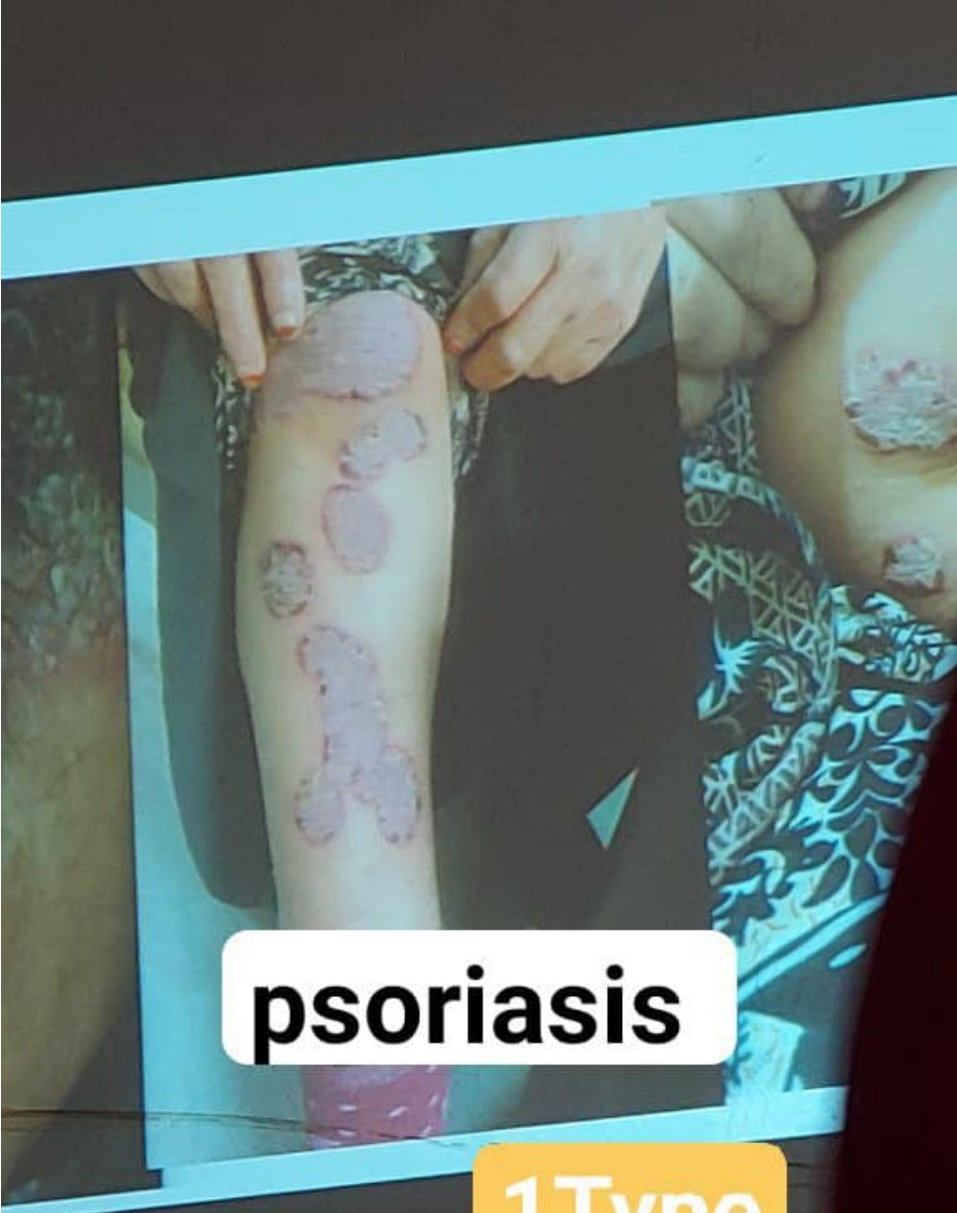

psoriasis

1 Type
2 predisposing
factor
3 Treat



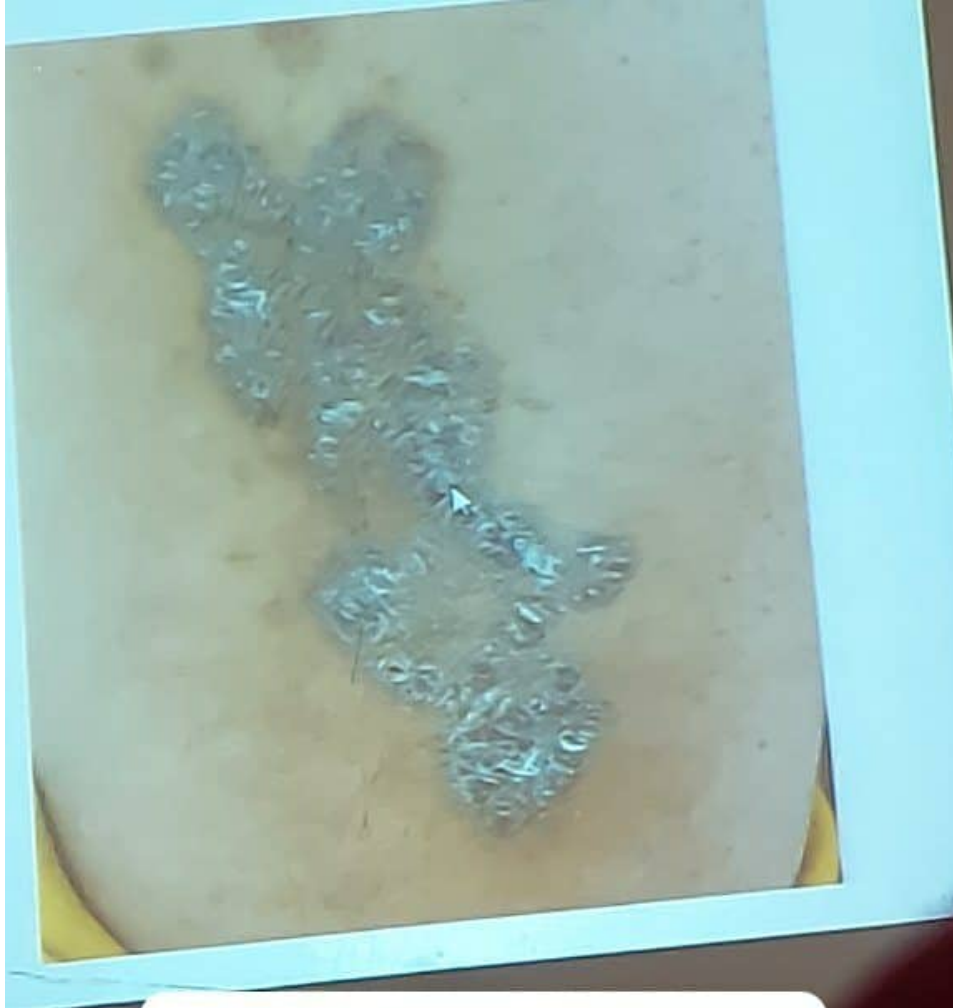

lichen planus

1 Diagnosis

2 cause

3 DD

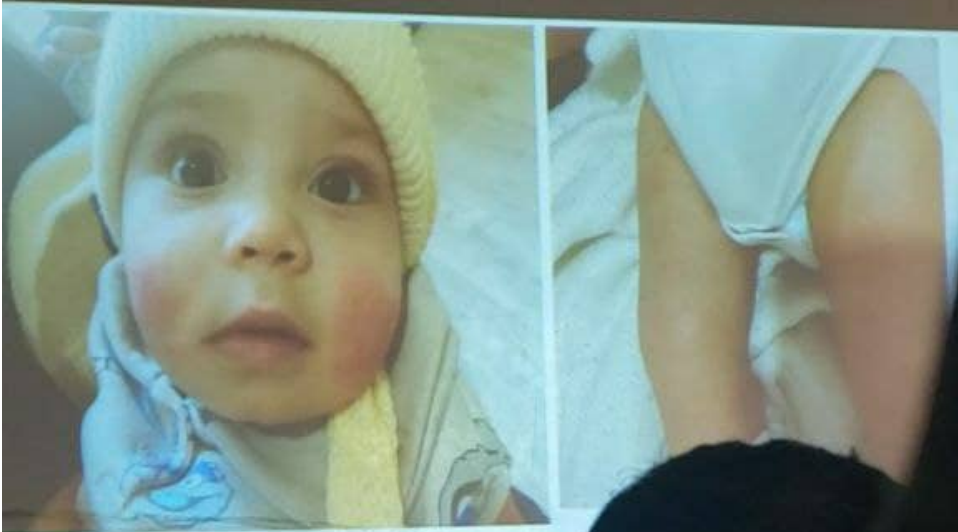

atopic dermatitis

D.
factor
Type

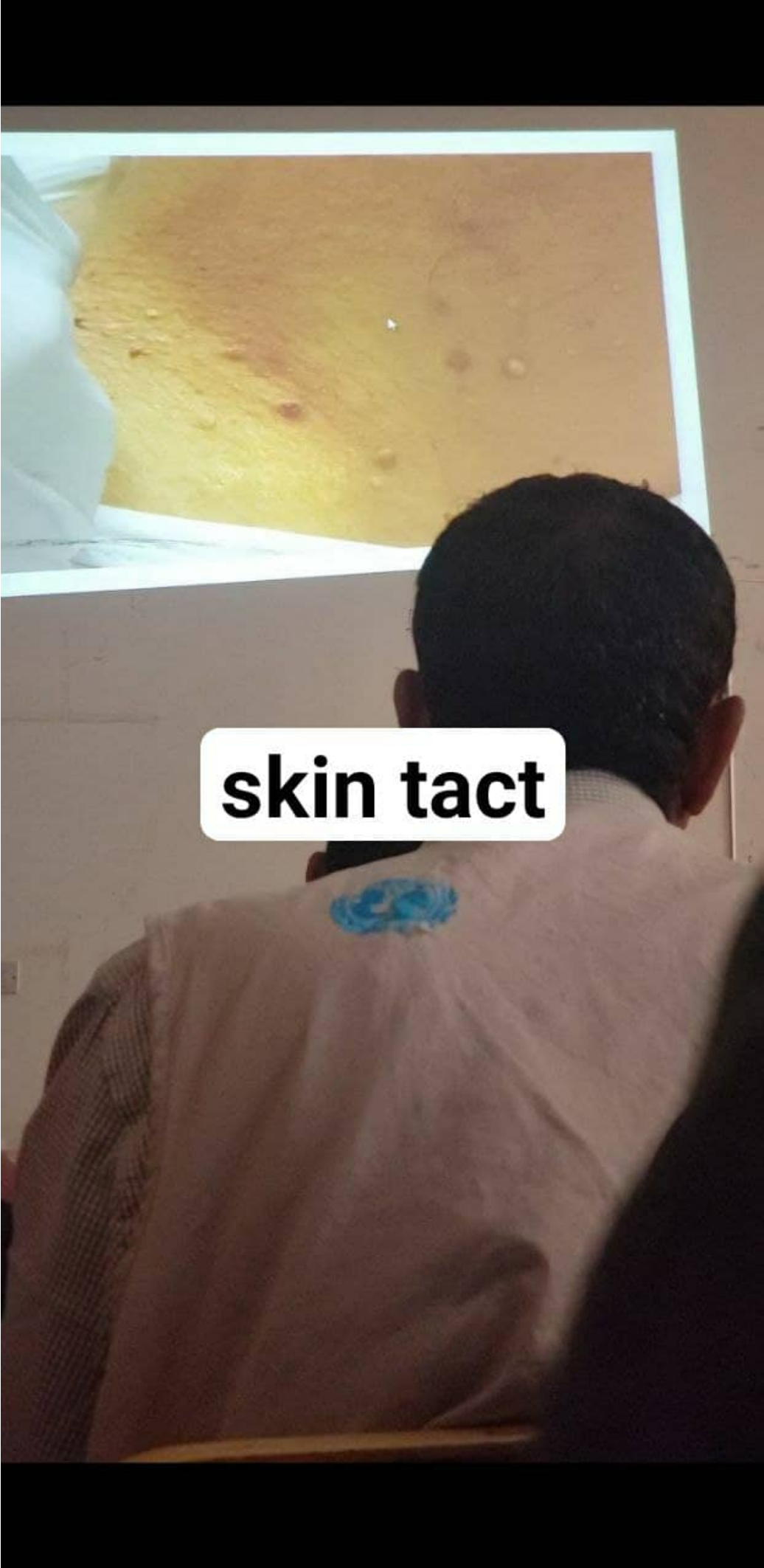

skin tact



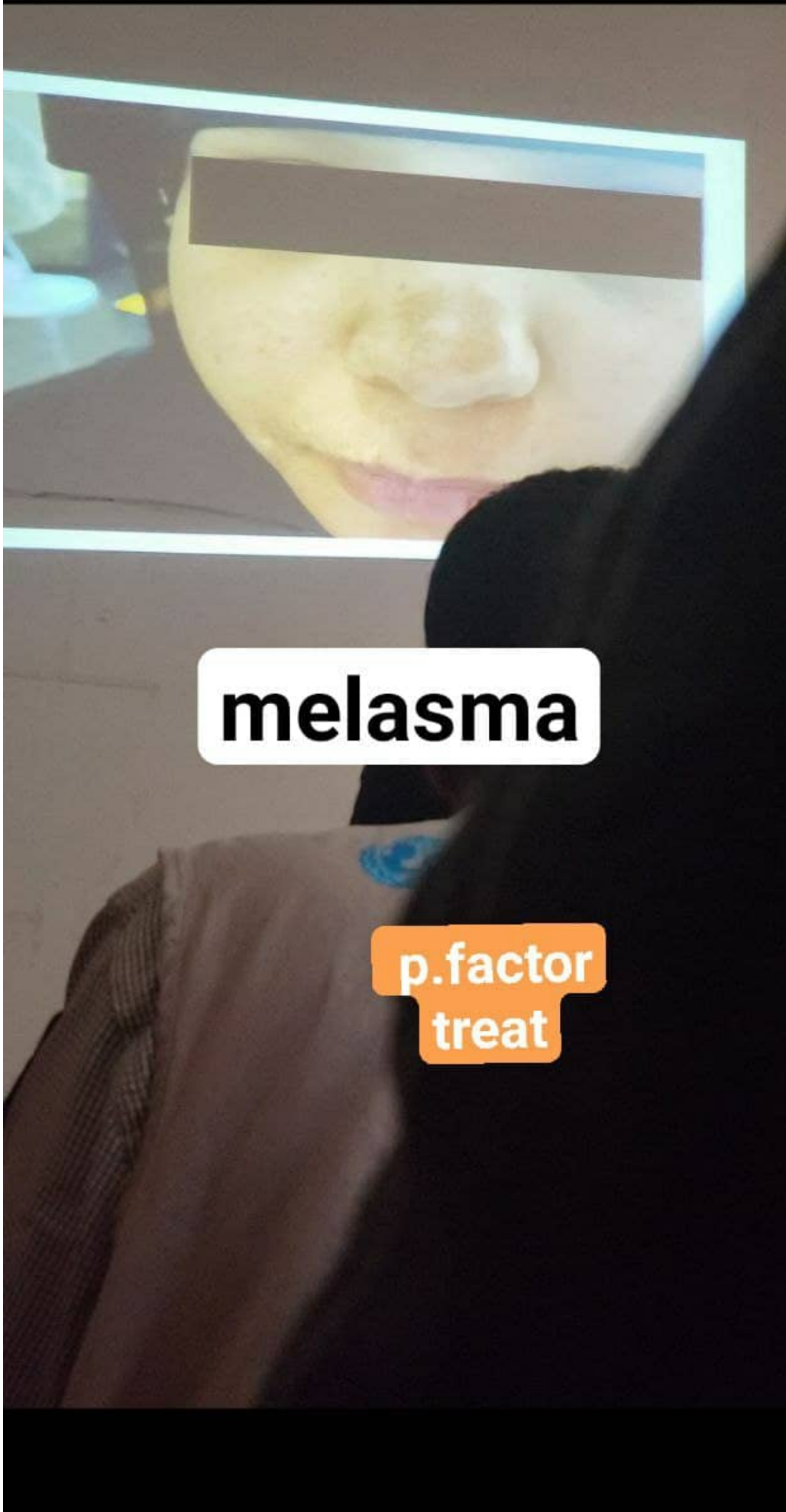

melasma

**p.factor
treat**



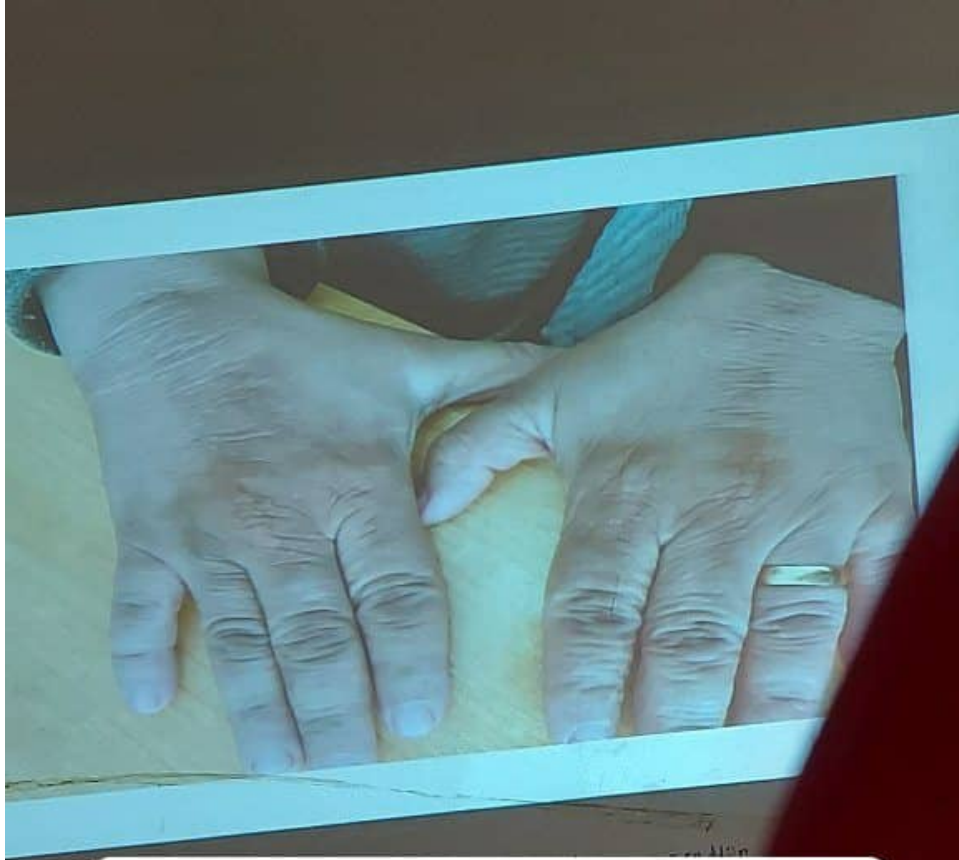

chronic eczema



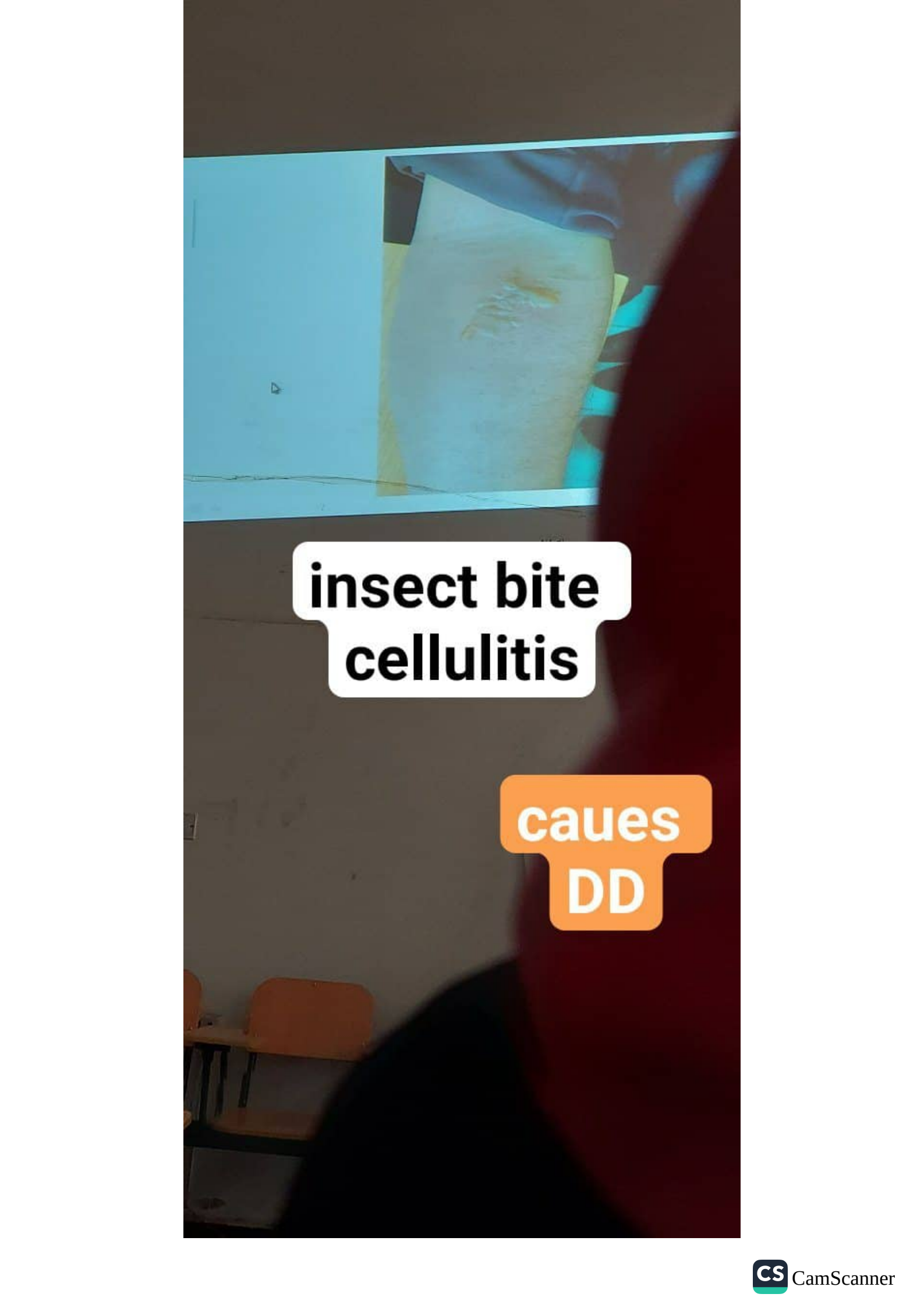

The background of the slide is a photograph of a person's arm. A yellow bandage is wrapped around the forearm. A white text box with a drop shadow is overlaid on the image.

**insect bite
cellulitis**

**causes
DD**



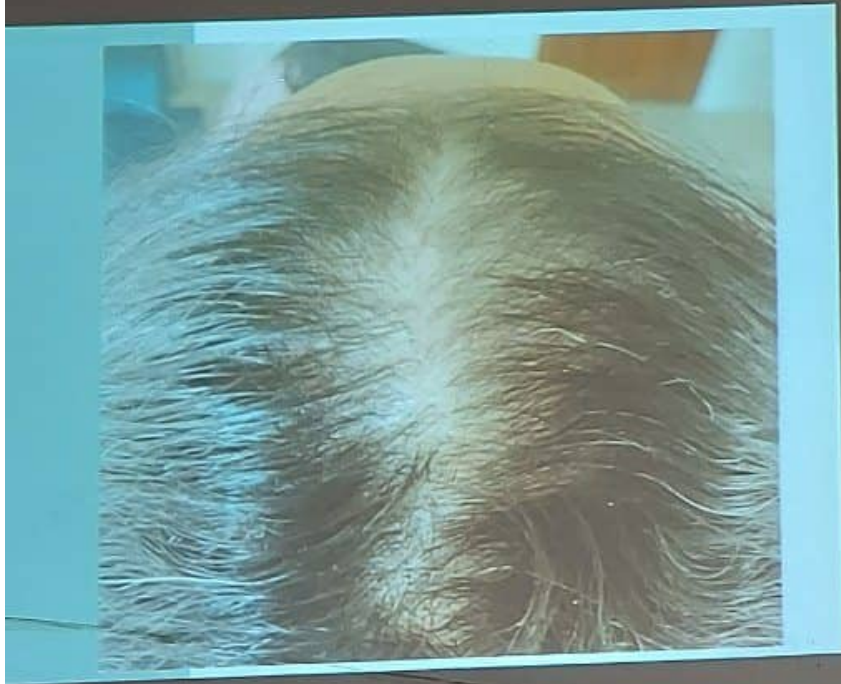

hair loss

**ass with
type
treat**



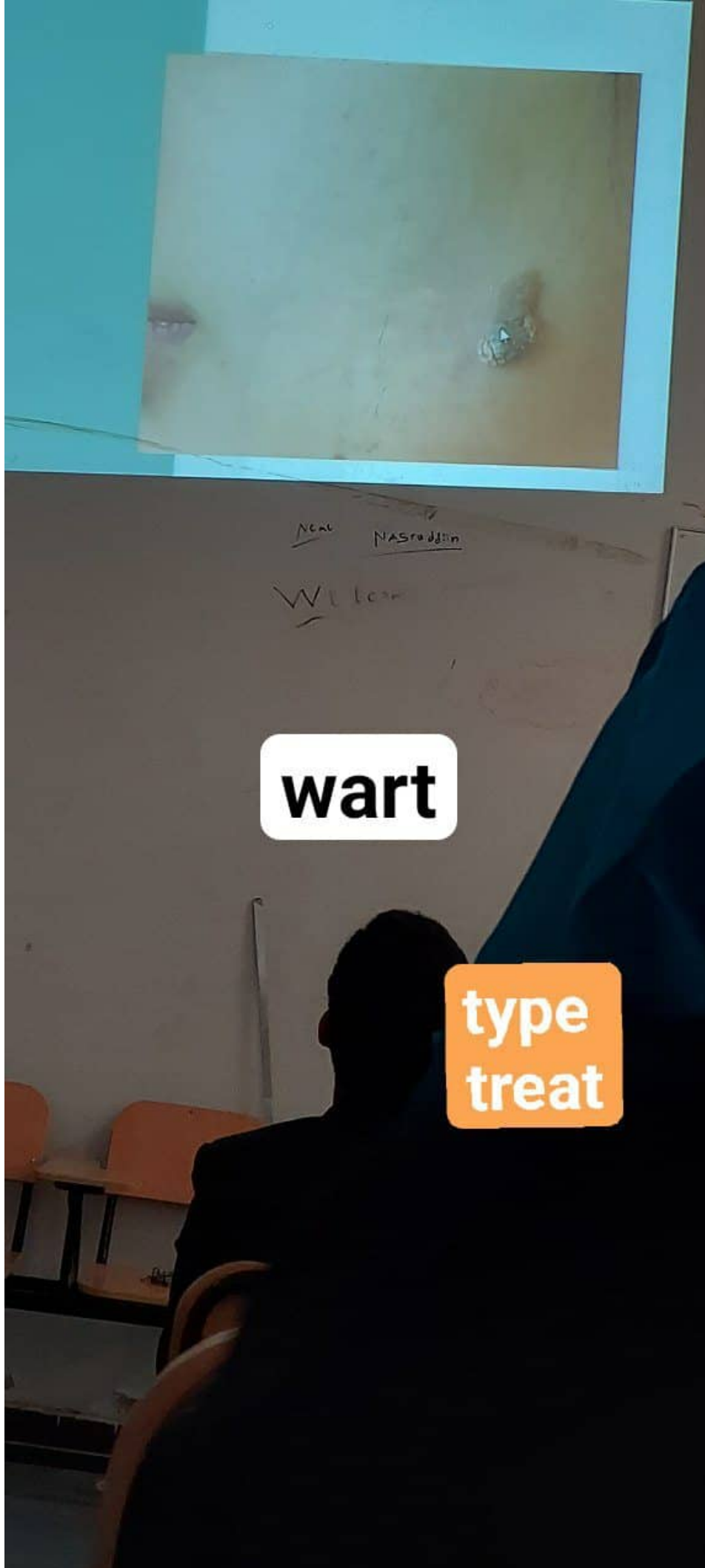

wart

**type
treat**



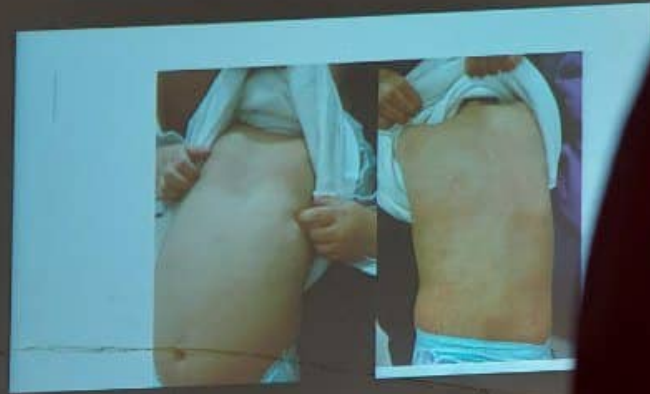

urtecria

D.
Treat



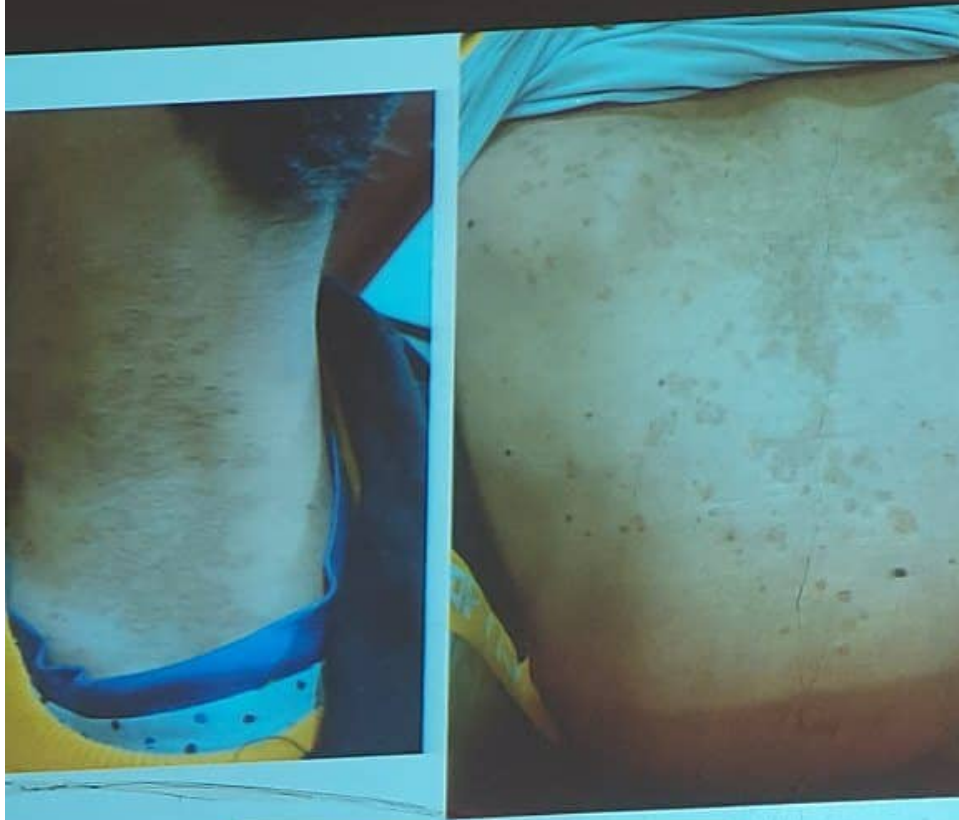

versicolor

D.
treat



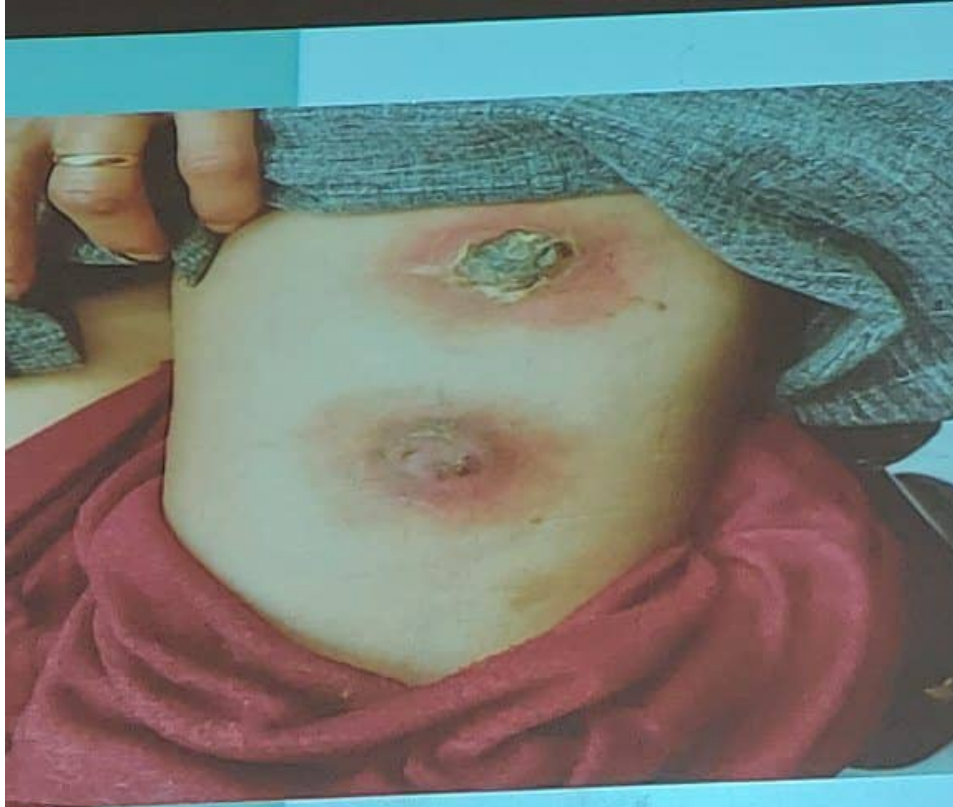

acute ecthyma

cause
treat



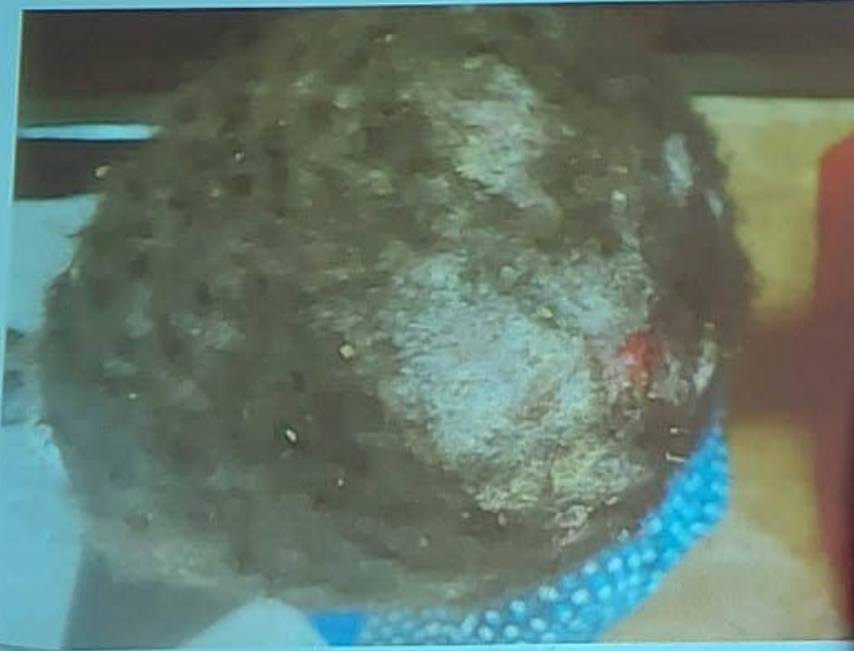

tinea kerion

1 type of tinea
capitis
2 treat



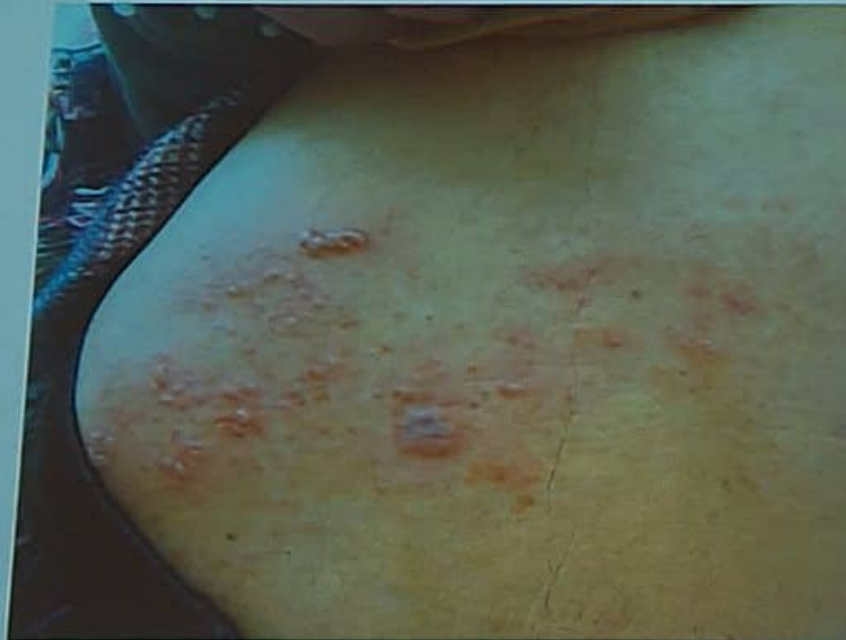

herpes zoster

Nene

NASraddin

W

**org
treat**



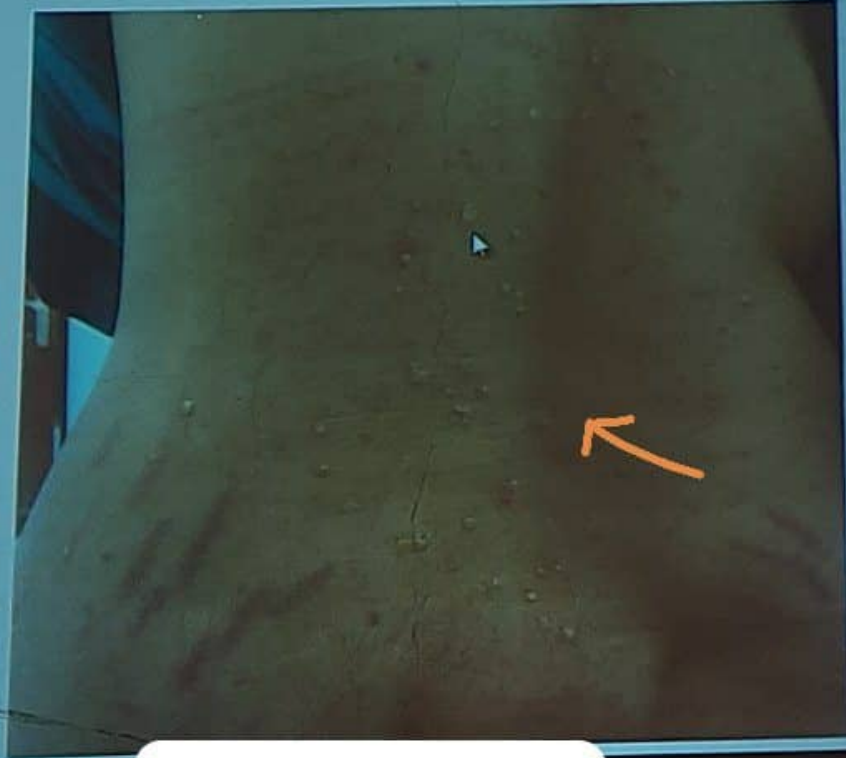

**guttate
psoriasis**